# LEFT VENTRICULAR NONCOMPACTION CARDIOMYOPATHY: A SCOPING REVIEW

O.S. Ogah<sup>1,2</sup>, E.P. Iyawe<sup>3</sup>, K.F. Okwunze<sup>3</sup>, C.A. Nwamadiegesi<sup>3</sup>, F.E. Obiekwe<sup>3</sup>, M.O. Fabowale<sup>2</sup>, M. Okeke<sup>3</sup>, O.A. Orimolade<sup>2</sup>, O.V. Olalusi<sup>2</sup>, A. Aje<sup>2</sup>, A. Adebiyi<sup>1,2</sup>

1. Department of Medicine, University of Ibadan, Ibadan, Nigeria.

2. Department of Medicine, University College Hospital, Ibadan, Nigeria.

3. Alexander Brown Hall, College of Medicine, University of Ibadan, Nigeria.

Correspondence:	ABSTRACT
Dr. O.S. Ogah	Introduction: There has been an upsurge in the reporting of cases of Left
Cardiology Unit,	Ventricular Noncompaction (LVNC) cardiomyopathy in medical literature
Department of Medicine,	in the last 35 years due to advances in medical imaging.
University of Ibadan/	The condition was first described in 1926 and the first reported case by
University College Hospital,	echocardiography was in 1984. The American Heart Association considers
Ibadan, Nigeria	LVNC a primary cardiomyopathy of genetic origin, while the European Society
E-mail: osogah56156@gmail.com	of Cardiology and the World Health Organization grouped it as an unclassified
	cardiomyopathy. Its variability in terms of genetic profile, phenotypic
	expression, clinical presentation, and histopathological findings makes it
Submission Date: 22nd July, 2022	somewhat a variant of other cardiomyopathies.
Date of Acceptance: 30th Oct., 2023	Case presentation: Patients with LVNC cardiomyopathy may not have any
Publication Date: 1st Nov., 2023	symptoms or may present with ventricular arrhythmias, heart failure,
	thromboembolism, or sudden death. LVNC cardiomyopathy diagnosis is
	typically made by echocardiography, although there are higher resolution
	cardiac imaging techniques. Management will depend on the patient's clinical
	presentation. Due to its genetic association, there is a need to screen living
	relatives once the diagnosis is made in an individual.
	<i>Conclusion:</i> The aim of this paper is to review current knowledge on this condition

condition.

Keyword: Non-compaction, Cardiomyopathy, Genetics, Echocardiography

#### **INTRODUCTION**

Left Ventricular Noncompaction (LVNC) cardiomyopathy, also known as "spongy myocardium" or "zaspopathy," is a congenital defect in which there is a developmental arrest of the normal compaction process of the myocardium during the first trimester.1 This leads to the formation of two layers of myocardium: the compacted and noncompacted layer.<sup>2</sup> There are three prominent features in LVNC: left ventricular trabeculations, deep intertrabecular recesses communicating with the ventricular cavity and a thin compacted epicardial layer. Together, these impair the heart's ability to pump blood around the body leading to cardiomyopathy.3-5 The morphological changes are typically seen around the apex and the lateral walls of the myocardium. LVNC can occur as part of a syndromic congenital anomaly<sup>6-</sup> <sup>8</sup> and can also occur in isolation from other congenital abnormalities.<sup>4,9–11</sup> The disease is associated with high morbidity and mortality due to thromboembolic events, arrhythmias and heart failure.4,12 In this paper we review current knowledge on this condition.

### HISTORICAL PERSPECTIVE

In the past, newborns with spongy myocardium were usually found with other congenital cardiac anomalies.<sup>13,14</sup> In 1984, due to the advent of better imaging modalities such as echocardiography, the first published case of spongy myocardium without associated cardiac anomalies was documented.<sup>15</sup> In this article, it was called "persistence of isolated myocardial sinusoids," and this term was used for other subsequent cases.16 Thereafter, Chin et al. proposed the term "isolated non-compaction of the left ventricular myocardium."<sup>17</sup> Since then, many terms have been used to describe LVNC, including spongy myocardium, honeycomb myocardium, fetal myocardium, noncompaction cardiomyopathy, hypertrabeculation syndrome and left ventricular noncompaction cardiomyopathy. A graphic representation of the history of LVNC is shown in Figure 1.

#### EPIDEMIOLOGY

There appears to be an increasing prevalence of LVNC; however, this could be attributed to the

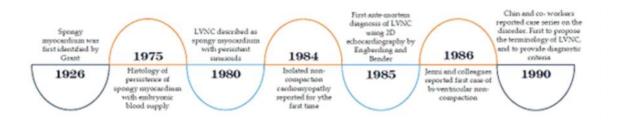

Figure 1: Historical timeline of LVNC

emergence of better imaging modalities.<sup>12</sup> The true prevalence of LVNC cannot be estimated as results vary greatly depending on the imaging modality used and the population studied. In a 2020 meta-analysis, the prevalence was found to be 1.28% among the population studied using echocardiography, while it was 14.79% among the population assessed with cardiac magnetic resonance imaging.<sup>18</sup> In the pediatric population, a prevalence of 0.14-1.3% has been documented using echocardiography. A US study found the prevalence of LVNC to be 9.5% in children while 9.2% was documented in Australia.19 The prevalence of LVNC is estimated to be between 0.01% and 0.27% of all adult patients referred for echocardiography.<sup>2,20-22</sup> In the general populace, it is between 0.05% and 0.25% per year.23,24 In the sporadic form, there is no significant difference in the prevalence of LVNC between both sexes.<sup>25</sup> LVNC is not very common among whites.<sup>26</sup> There seems to be a higher prevalence (about 30%) among black patients presenting with heart failure. A study among African athletes found that up to 15% almost fulfilled the echocardiographic criteria for LVNC.27,28 Few cases of LVNC in some sub-Saharan African countries such as Djibouti<sup>29</sup>, South Africa<sup>30,31</sup>, Gabon<sup>32</sup>, Cote d'Ivoire<sup>33</sup>, and Nigeria<sup>34,35</sup>, have been reported in literature. The epidemiology of LVNC is summarized in Table 1.27,36,37

### EMBRYOLOGY

The first functional organ to develop in humans is the heart. It starts to develop by the third week of intrauterine life, and by the seventh week, a fourchambered heart has been formed.<sup>38</sup> The development of the myocardium evolves through four distinct phases. (i) Formation of early heart tube: Heart morphogenesis begins with the migration of cardiac progenitor cells to the ventral midline, where the embryonic endoderm induces the adjacent mesoderm to develop into a tubular heart structure, made up of a monolayered myocardium and endocardium lining the inner wall and an extracellular matrix between them.<sup>39</sup> (ii) Emergence of trabeculations: As the myocardial cells begin to proliferate, the endocardial cells invaginate, and the inner layer of myocardial cells begins to form projections into the heart lumen, known as trabeculations. These trabeculations create an increased surface area for diffusion of nutrients from the blood to the heart as, at this stage, the coronary vessels have not developed. (iii) Trabecular remodeling: At around 5-8 weeks, the formation of the coronary plexus increases blood flow to the myocardial cells, and the trabeculations begin to collapse, giving rise to a compact ventricular wall. This compaction process starts from the base of the heart and proceeds toward the apex.<sup>40</sup> (iv) Development of a multilayered spiral structure: The myocardium develops into a multilayers

Table 1: Summary of the prevalence of LVNC cardiomyopathy in adults

Based on Echocardiography				
Population	Prevalence (%)	95% CI		
Pooled prevalence	1.28%	0.95-1.64		
Apparently healthy persons	1.05	0.00-7.88		
Athletes	3.16	0.26-8.84		
Pregnant women (Primigravida)	18.63			
Cardiac patients	0.90	0.64-1.20		
Non-cardiac patients	2.21	0.24-5.46		
Based on Cardiac Magnetic Resonance Imaging				
Population	Prevalence (%)	95% CI		
Pooled Prevalence	14.79	8.85-21.85		
Apparently healthy persons	15.03	8.94-22.24		
Athletes	27.29	13.58-43.27		
General Population	19.72	11.64-29.28		
Cardiac patients	9.76	4.59-16.56		
Non-cardiac patients	36.21	23.64-49.72		

structure and the heart develops into a spiral organ. A balance in ventricular trabeculation and compaction is needed for normal heart structure and function.<sup>41</sup> LVNC occurs due to an early arrest in the compaction process. Because the normal compaction proceeds towards the apex, non-compaction more commonly occurs at the apex.<sup>36</sup>

# PATHOGENESIS

The precise mechanism by which LVNC occurs is unknown, but studies suggest that this normal compaction process does not occur in patients with LVNC, leading to a loose myocardial meshwork (Fig 2).<sup>27</sup> A defect in the compaction process of the

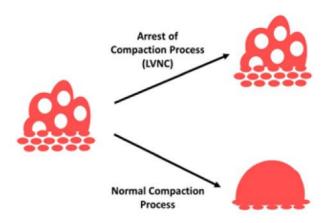

Figure 2: Embryological basis of LVNC

Genes associated with L	VNC	Chromosome number
TTN	Titin	2q31
HCN4	Hyperpolarization activated cyclic nucleotide gated potassium	15
	channel 4	4.4
MYH7	Myosin heavy chain 7	14
RYR2	Ryanodine receptor 2	1q43
SCN5A	Sodium voltage-gated channel alpha subunit 5	3p21
DTNA	Dystrobrevin alpha	18q12
LMNA	Lamin A/C	1q11-23
TAZ-G4.5	Tafazzin	Xq28
LDP3	LIM Domain-binding protein 3	1q23
TPM1	Tropomyosin 1	15q22

 Table 2: Genes associated with LVNC and their location

trabeculae is the proposed mechanism for ventricular noncompaction. Therefore, ventricular noncompaction is sometimes called hypertrabeculation, although it has been found that hypertrabeculation is not seen in all cases of noncompaction in mouse models.<sup>42</sup> Newer studies

have proposed that LVNC is not due to an arrest of the compaction process but, rather, an ingrowing of the compacted myocardium into the ventricular lumen in a trabecular fashion.<sup>43</sup>

Table 3: Clinical conditions and	l genetic	syndromes	associated	with LVNC
----------------------------------	-----------	-----------	------------	-----------

0 ,	
Associated Clinical Conditions	Congenital heart defects
	Ebstein anomaly (with or without
	gene mutations
	Familial cardiomyopathy
Associated Genetic Syndromes	Barth syndrome
	Noonan syndrome
	Roifman syndrome
	X-linked disorder with cyclic
	neutropenia
	Skeletal myopathy
	Mitochondrial functional impairment
	3-methyl-glutamic aciduria
	Lactic acidosis
	Growth deficiency
	Cardiolipin deficiency
	1p36 gene deletion syndrome
	Holt-Oram syndrome
	Sengers syndrome
	Kearns-Sayre syndrome

# GENETICS

Various genetic defects have been associated with the pathogenesis of LVNC. The genetic defects are often limited and show heterogenicity<sup>44</sup>. Mutations associated with LVNC include TTN, HCN4, MYH7, RYR2, SCN5A, alpha-dystrobrevin (DTNA), lamin A/C (LMNA), tafazzin (TAZ-G4.5), sarcomere protein genes and LIM domain-binding protein 3 (ZASP/LDP3)<sup>27,43–49</sup> as shown in table 2. LVNC can be sporadic or familial. In patients with the familial form of LVNC, the mode of inheritance could be X-linked, autosomal-dominant or mitochondrial inheritance patterns<sup>6,45,50</sup>. Robust reviews on the molecular basis of LVNC has been described extensively in literature<sup>51,52</sup>

Left ventricular noncompaction has also been found to be associated with syndromes such as Barth, Roifman and Noonan syndromes<sup>6–8</sup>. Other clinical conditions associated with LVNC are summarized in Table 3.

### HISTOLOGY

The patterns of left ventricular non-compaction cardiomyopathy identified at autopsy include broad trabeculae, coarse trabeculae and sponge-like interlacing small muscle bundles. The best histological clue for diagnosing LVNC is the presence of papillary muscles that are not well-formed.<sup>53</sup>

#### **CLINICAL PRESENTATION**

The clinical presentation of patients with left ventricular non compaction is variable; ranging from asymptomatic disease to congestive heart failure, cardiac arrhythmias, thromboembolic phenomena, and sudden cardiac death.<sup>54,55</sup> It is said to take approximately 3.5 years to diagnose LVNC from the time of initial presentation due to similarities in symptomatology with other cardiomyopathies.<sup>21,56</sup>.

#### **Congestive Heart Failure**

Congestive heart failure is the most common form of presentation in patients with LVNC. They present with typical symptoms of heart failure, including worsening exertional dyspnoea, orthopnoea, and lower extremity edema. Tachypnoea is the most common presentation. Diastolic dysfunction is often due to abnormal relaxation and restrictive filling caused by numerous prominent trabeculae while systolic dysfunction is usually from sub-endocardial hypoperfusion and microcirculation dysfunction.<sup>27,57–59</sup>

### **Cardiac Arrhythmias**

The type of arrhythmia caused by LVNC may be agedependent, with Wolff-Parkinson-White syndrome and ventricular tachycardia being more common in children while atrial fibrillation and ventricular arrhythmias are typically seen in adults.<sup>21,60</sup> The other associated electrocardiographic features include paroxysmal supraventricular tachycardia, left bundle branch block, fascicular block, atrioventricular block and T-wave inversions.<sup>4,61</sup>

#### Thromboembolism

Thromboembolism is often due to impaired LV function, presence of atrial fibrillation and abnormal myocardial trabecular that predispose patients to stroke, mesenteric ischaemia, systemic arterial emboli, pulmonary embolism and isolated RV thrombi, although rarely.<sup>57</sup>

### Sudden cardiac death

Patients with LVNC may present with sudden death due to heart failure, arrhythmias, or thromboembolic phenomena<sup>62</sup>.

## DIAGNOSIS

Diagnosis of LVNC is mainly by echocardiographic findings, although other imaging modalities such as computed tomography, angiography and magnetic resonance imaging can be used. LVNC is diagnosed by imaging the LV and comparing the trabeculation thickness with the thickness of the compacted myocardial wall. Further evaluation can be done with contrast-enhanced CT scan and contrast left ventriculography (LVG). LVNC changes are more pronounced around the apex and lateral walls of the myocardium. This typically occurs in the absence of any coexisting congenital lesion. Further review of the images may show LV systolic dysfunction with depressed ejection fraction and regional wall motion abnormalities involving the noncompacted area.<sup>53</sup>

## Echocardiography Criteria

There are three non-standardized sets of criteria to diagnose LVNC by echocardiography<sup>63</sup> as shown in Table 4.

Chin *et al.* first proposed that when the ratio of the distance between the epicardium and the trough of the trabeculation recess to the distance between the epicardium and the peak of the trabeculation is less than 0.5 at end-diastole, then it is diagnostic of LVNC.<sup>17</sup> It is not used in clinical practice.

The criteria by Jenni and colleagues is the most acceptable and widely used in clinical practice. It proposes the maximum ratio of the noncompacted to compacted myocardial wall > 2 at end of systole, presence of characteristic trabeculations with deep recesses between them, evidence of blood flow in the

	0 1		
Author	Chin <i>et al.</i> <sup>17</sup>	Jenni <i>et al.</i> <sup>16</sup>	Stollberger et al.22
Year	1990	2001	2013
Criteria	Ratio of X to Y taken at	Ratio of noncompacted to	>3 trabeculations from
	mitral valve, papillary	compacted myocardium at	LV wall
	muscles and apex is less	thickest part of myocardium	Trabeculations form
	than 0.5	> 2	noncompacted part of
	Where X is distance from	Presence of characteristic	bilayered myocardium
	epicardium to trough of	trabeculations	Perfusion of
	intertrabecular recesses	Deep recesses between	intertrabecular recesses
	Where Y is distance from	trabeculations	Trabeculations move
	epicardium to peak of	Evidence of blood flow in	with compacted
	trabeculations	recesses	myocardium
		Absence of coexisting	
		cardiac abnormality	
Cardiac Phase	End-diastole	End-systole	Trabeculations – End-
			diastole
			2-layered myocardium –
			End systole
			Perfusion of recesses -
			End diastole

Table 4: Echocardiographic criteria for LVNC cardiomyopathy

LV: Left Ventricular

recesses and absence of coexisting cardiac abnormalities.<sup>64</sup>

Stöllberger and colleagues<sup>65</sup> suggested that the number of trabeculations visible in the apical view of the left ventricle during end-diastole should be used in diagnosing LVNC. It made use of four criteria to make a diagnosis of LVNC: (a) More than 3 trabeculations protruding from LV wall in end-diastole; (b) Perfusion of intertrabecular recesses from ventricular cavity at end-diastole seen on color doppler or contrast echocardiography; (c) Trabeculae form the noncompacted part of a bilayered myocardium in end-systole; and (d) Trabeculae move with compacted myocardium.

Other echocardiographic modalities like speckle tracking and strain rate imaging can be used to identify characteristic pattern of myocardial texture. They are especially useful in differentiating LVNC from similar cardiac conditions such as dilated cardiomyopathy and hypertrophic cardiomyopathy, in order to avoid overdiagnosis of the disease.<sup>66,67</sup> The use of echocardiography for the diagnosis of LVNC is not without its limitations. The operator-dependent nature

**Table 5:** Cardiac magnetic resonance imaging criteriafor LVNC cardiomyopathy

Author	Petersen et al.
Year	2005
Criteria	Ratio of noncompacted to
	compacted myocardial segment
	with most prominent
	trabeculations $> 2.3$
Cardiac Phase	End-diastole

of echocardiography and the difficulty that can be experienced with visualizing the apex and trabeculations are some of the limitations. However, the diagnostic yield can be improved by the use of contrast medium.<sup>68</sup>

# Cardiac Magnetic Resonance Imaging (MRI) Criteria

The most sensitive method of diagnosing LVNC is through the use of Cardiac MRI, using the noncompacted/compacted wall ratio in end-diastole.69 It is useful when the apex cannot be visualized with echocardiography.4 It can also identify two-layered structures in segments like anterior, inferior, anterolateral and inferolateral better than echocardiography<sup>70</sup>. To diagnose LVNC on cardiac MRI, one takes three diastolic long axis views and choose the myocardial segment with the most prominent myocardial trabeculations to measure the NC/C ratio at the end of diastole. Diagnosis is made when NC/C ratio is >2.3. One of the limitations to the use of MRI in diagnosing LVNC is its high cost, which is marked in regions where health insurance is inadequate.68

### Left Ventriculography

Left ventricular ventriculography (LVG) is an invasive procedure and it is indicated in patients with non-obstructive coronary artery disease, reduced LV function and a decreased ejection fraction. It is not done routinely.<sup>23</sup>

### MANAGEMENT

There is no specific management guideline for LVNC. Management is guided by the symptomatology of the patients, although some patients receive cardiac transplant.<sup>71</sup> Treatment of heart failure usually requires the use of a combination of beta-blockers, ACE inhibitors/ARB, diuretics, medications and aldosterone antagonists.<sup>27</sup> Heart failure can also be managed by using cardiac resynchronization which could improve left ventricular function when the indication is fulfilled.<sup>72</sup> Symptomatic ventricular arrhythmias with impaired systolic function should be treated with electrical or chemical defibrillation especially in patients with EF<35%. WPW syndrome or other types of AV nodal reentrant tachycardia should be managed with radiofrequency ablation.55 Chronic warfarin therapy is indicated in patients with a history of thromboembolism, atrial fibrillation, and/or an LVEF <40% due to the risk of thrombus formation within intratrabecular recesses.<sup>27</sup> LV remodeling surgery is effective in managing LVNC associated with large LV dimension and depressed ejection fraction.73 If there are associated conditions as in syndromic LVNC, management will also include the treatment for the associated conditions such as in congenital heart disease.

### SCREENING

Echocardiographic screening of family members of patients with LVNC is suggested in literature.<sup>74,75</sup> Patients with LVNC are also encouraged to undergo timed neurological evaluations whether they manifest symptoms or not.<sup>76</sup> This may also include genetic screening.

#### PROGNOSIS

Recent advances in medicine, especially in the management of arrhythmia have led to improved prognosis in patients with LVNC. Early age at presentation and increased end-diastolic diameter have been associated with a poor prognosis<sup>77</sup>. The condition is also associated with an increased risk of adverse cardiovascular events<sup>78</sup>.

# CONCLUSION

LVNC remains a major cause of morbidity and mortality by predisposing patients to other cardiovascular diseases. With the advent of newer imaging techniques, and the presence of widely accepted diagnostic criteria, this condition is becoming more demystified. The management is symptomatic and case-specific, although cardiac transplant remains the definitive treatment. Screening with echocardiography is advisable in individuals with a family history of the disease.

#### REFERENCES

- 1. Vizzardi E, Nodari S, Metra M, Dei Cas L. Noncompaction of the ventricular myocardium. *Heart Int.* 2006;2(3-4):178.
- 2. **Benjamin MM**, Khetan RA, Kowal RC, Schussler JM. Diagnosis of left ventricular noncompaction by computed tomography. Proc (Bayl Univ Med Cent). 2012; 25(4):354-356.
- 3. Reynen K, Bachmann K, Singer H. Spongy myocardium. Cardiology. 1997; 88(6):601-602.
- 4. Shemisa K, Li J, Tam M, Barcena J. Left ventricular noncompaction cardiomyopathy. Cardiovasc Diagn Ther. 2013; 3(3):170.
- 5. **Singh DP,** Patel H. Left Ventricular Noncompaction Cardiomyopathy. In: (fl): TI, editor. StatPearls. StatPearls Publishing; 2022.
- Bleyl SB, Mumford BR, Brown-Harrison *et al.* Xq28-linked noncompaction of the left ventricular myocardium: Prenatal diagnosis and pathologic analysis of affected individuals. Am J Med Genet. 1997; 72(3):257–265.
- Mandel K, Grunebaum E, Benson L. Noncompaction of the myocardium associated with Roifman syndrome. Cardiol Young. 2001; 11(2):240–243.
- 8. **Sublett JA,** Prada CE, Jefferies JL. Case report: Left ventricular noncompaction cardiomyopathy and RASopathies. Eur J Med Genet. 2017; 60(12): 680–684.
- 9. Weiford BC, Subbarao VD, Mulhern KM. Noncompaction of the ventricular myocardium. Circulation. 2004; 109(24):2965–2971.
- 10. **Rosa LV,** Salemi VMC, Alexandre LM, Mady C. Noncompaction cardiomyopathy: a current view. Arq Bras Cardiol. 2011; 97(1):e13–9.
- 11. **Roberts WC,** Karia SJ, Ko JM, *et al.* Examination of isolated ventricular noncompaction (hypertrabeculation) as a distinct entity in adults. Am J Cardiol. 2011; 108(5):747–752.
- 12. **Oechslin E,** Jenni R. Left ventricular noncompaction revisited: A distinct phenotype with genetic heterogeneity? Eur Heart J. 2011; 32(12):1446–1456.
- 13. **Bellet S,** Gouley BA. Congenital heart disease with multiple cardiac anomalies: report of a case showing aortic atresia, fibrous scar in myocardium and embryonal sinusoidal remains. Am J Med Sci. 1932; 183(4):458–464.
- 14. **Dusek J,** Ostadal B, Duskova M. Postnatal persistence of spongy myocardium with embryonic blood supply. Arch Pathol. 1975; 99(6):312–317.
- 15. **Engberding R,** Bender F. Identification of a rare congenital anomaly of the myocardium by two-dimensional echocardiography/ : Persistence of

isolated myocardial sinusoinds. Am J Cardiol. 1984; 53(11):1733–1734.

- 16. Jenni R, Goebel N, Tartini R, et al. Persisting myocardial sinusoids of both ventricles as an isolated anomaly: Echocardiographic, angiographic, and pathologic anatomical findings. Cardiovasc Interv Radiol. 1986; 9(3):127–131.
- Chin TK, Perloff JK, Williams RG, et al. Isolated noncompaction of left ventricular myocardium. A study of eight cases. Circulation. 1990; 82(2):507–513.
- Ross SB, Jones K, Blanch B, *et al.* A systematic review and meta-analysis of the prevalence of left ventricular non-compaction in adults. Eur Heart J. 2020; 41(14):1428-1436b.
- 19. Andrews RE, Fenton MJ, Ridout DA, Burch M. New-onset heart failure due to heart muscle disease in childhood: a prospective study in the United kingdom and Ireland. Circulation. 2008; 117(1):79–84.
- Özkutlu S, Ayabakan C, Çeliker A, Elshershari H. Noncompaction of ventricular myocardium: A study of twelve patients. J Am Soc Echocardiogr. 2002; 15(12):1523–1528.
- 21. **Ritter M,** Oechslin E, Sütsch G, *et al.* Isolated noncompaction of the myocardium in adults. Mayo Clin Proc. 1997; 72(1):26–31.
- 22. Stöllberger C, Finsterer J. Left ventricular hypertrabeculation/noncompaction. J Am Soc Echocardiogr. 2004; 17(1):91–100.
- 23. Engberding R, Stöllberger C, Ong P, *et al.* Isolated non-compaction cardiomyopathy. Dtsch Arztebl Int. 2010; 107(12):206–213.
- 24. **Stöllberger C,** Winkler-Dworak M, Blazek G, Finsterer J. Prognosis of left ventricular hypertrabeculation/noncompaction is dependent on cardiac and neuromuscular comorbidity. Int J Cardiol. 2007; 121(2):189–193.
- 25. Zambrano E, Marshalko SJ, Jaffe CC, Hui P. Isolated noncompaction of the ventricular myocardium: clinical and molecular aspects of a rare cardiomyopathy. Lab Invest. 2002; 82(2):117– 122.
- 26. Lachhab A, Doghmi N, Elfakir Y, *et al.* Insights from magnetic resonance imaging of left ventricular non-compaction in adults of North African descent. Int Arch Med. 2012; 5(1):5.
- 27. **Udeoji DU,** Philip KJ, Morrissey RP, *et al.* Left ventricular noncompaction cardiomyopathy: Updated review. Ther Adv Cardiovasc Dis. 2013; 7(5):260–273.
- 28. **Kohli SK,** Pantazis AA, Shah JS, *et al.* Diagnosis of left-ventricular non-compaction in patients with left-ventricular systolic dysfunction: Time for a reappraisal of diagnostic criteria? Eur Heart J. 2008; 29(1):89–95.

- 29. **Massoure PL**, Lamblin G, Bertani A, *et al.* [Rare cause of heart failure in an elderly woman in Djibouti: left ventricular non compaction]. Med Trop (Mars). 2011;71(5):505-507.
- 30. **Ker J**, Van Der Merwe C. Isolated left ventricular non-compaction as a cause of thrombo-embolic stroke: a case report and review. Cardiovasc J S Afr. 2006;17(3):146-147.
- 31. **Peters F**, Dos Santos C, Essop R. Isolated left ventricular non-compaction with normal ejection fraction. Cardiovasc J Afr. 2011;22(2):90-93.
- 32. **Mipinda JB**, Ibaba J, Nkoghe DD, Kombila PA. [Family form of isolated left ventricular noncompaction; case of a mother and her son observed in Gabon]. Ann Cardiol Angeiol (Paris). 2013;62(1):56-59.
- 33. **Toure A**, Gnaoulé DT, Judicael A, *et al.* MRI aspects of left ventricular non compaction (LVNC): About 3 cases from Sub-Saharan Africa and review of the literature. Radiol Case Rep. 2022;17(4):1068-1075.
- Ogah OS, Adebayo O, Aje A, *et al.* Isolated left ventricular noncompaction: Report of a case from Ibadan, Nigeria. Nigerian Journal of Cardiology. 2016;13(2):148.
- 35. **Ogah OS**, Iyawe EP, Orimolade OA, *et al.* Left ventricular noncompaction in Ibadan, Nigeria. *Egypt Heart J.* 2023;75:69.
- Paterick TE, Umland MM, Jan MF, et al. Left ventricular noncompaction: A 25-Year Odyssey. J Am Soc Echocardiogr. 2012; 25(4):363–375.
- Cuevas J, Ptaszynski R, Cigarrán H, *et al.* Left ventricular noncompaction cardiomyopathy: Recent advances. Kardiol Pol. 2022; 80(5):529– 539.
- Tan CMJ, Lewandowski AJ. The transitional heart: From early embryonic and fetal development to neonatal life. Fetal Diagn Ther. 2020; 47(5):373– 386.
- Bartman T, Hove J. Mechanics and function in heart morphogenesis. Dev Dyn. 2005; 233(2):373– 381.
- 40. Sedmera D, Pexieder T, Vuillemin M, *et al.* Developmental Patterning of the Myocardium. Anat Rec. 2000; 258:319–337.
- 41. **Jenni R,** Rojas J, Oechslin E. Isolated noncompaction of the myocardium. N Engl J Med. 1999; 340(12):966–967.
- 42. **Zhang W,** Chen H, Qu X, *et al.* Molecular mechanism of ventricular trabeculation/ compaction and the pathogenesis of the left ventricular noncompaction cardiomyopathy (LVNC). Am J Med Genet C Semin Med Genet. 2013; 163C(3):144–156.
- 43. Jensen B, van der Wal AC, Moorman AFM, Christoffels VM. Excessive trabeculations in

noncompaction do not have the embryonic identity. Int J Cardiol. 2017; 227:325–330.

- 44. Ichida F, Tsubata S, Bowles KR, *et al.* Novel gene mutations in patients with left ventricular noncompaction or Barth syndrome. Circulation. 2001; 103(9):1256–1263.
- 45. **Sasse-Klaassen S,** Probst S, Gerull B, *et al.* Novel gene locus for autosomal dominant left ventricular noncompaction maps to chromosome 11p15. Circulation. 2004; 109(22):2720–2723.
- 46. **Shan L,** Makita N, Xing Y, *et al.* SCN5A variants in Japanese patients with left ventricular noncompaction and arrhythmia. Mol Genet Metab. 2008; 93(4):468–474.
- 47. **Richard P,** Ader F, Roux M, *et al.* Targeted panel sequencing in adult patients with left ventricular non-compaction reveals a large genetic heterogeneity. Clin Genet. 2019; 95(3):356–367.
- Bissler JJ, Tsoras M, Göring HHH, *et al.* Infantile dilated X-linked cardiomyopathy, G4.5 mutations, altered lipids, and ultrastructural malformations of mitochondria in heart, liver, and skeletal muscle. Lab Investig. 2002; 82(3):335–344.
- 49. Vatta M, Mohapatra B, Jimenez S, *et al.* Mutations in Cypher/ZASP in patients with dilated cardiomyopathy and left ventricular noncompaction. J Am Coll Cardiol. 2003; 42(11): 2014–2027.
- 50. Xing Y, Ichida F, Matsuoka T, *et al.* Genetic analysis in patients with left ventricular noncompaction and evidence for genetic heterogeneity. Mol Genet Metab. 2006; 88(1):71–77.
- 51. **Dong X**, Fan P, Tian T, *et al.* Recent advancements in the molecular genetics of left ventricular noncompaction cardiomyopathy. Clinica Chimica Acta. 2017;465:40-44.
- Rojanasopondist P, Nesheiwat L, Piombo S, et al. Genetic Basis of Left Ventricular Noncompaction. Circ Genom Precis Med. 2022;15(3):e003 517.
- 53. **Burke A,** Mont E, Kutys R, Virmani R. Left ventricular noncompaction: A pathological study of 14 cases. Hum Pathol. 2005; 36(4):403–411.
- 54. **Duru F,** Candinas R. Noncompaction of ventricular myocardium and arrhythmias. J Cardiovasc Electrophysiol. 2000; 11(4):493.
- Pignatelli RH, McMahon CJ, Dreyer WJ, et al. Clinical Characterization of Left Ventricular Noncompaction in Children: A Relatively Common Form of Cardiomyopathy. Circulation. 2003; 108(21):2672–2678.
- Nikoliæ A, Jovoviæ L, Ristiæ V, *et al.* A misinterpretation of the left ventricular non-compaction-adult patient with primary pulmonary hypertension. Med Pregl. 2011; 64(11–12):597–579.

- 57. **Agmon Y,** Connolly HM, Olson LJ, *et al.* Noncompaction of the ventricular myocardium. J Am Soc Echocardiogr. 1999; 12 (10):859–863.
- Soler R, Rodríguez E, Monserrat L, Alvarez N. MRI of subendocardial perfusion deficits in isolated left ventricular noncompaction. J Comput Assist Tomogr. 2002; 26(3):373–375.
- Jenni R, Wyss CA, Oechslin EN, Kaufmann PA. Isolated ventricular noncompaction is associated with coronary microcirculatory dysfunction. Journal of the American College of Cardiology. 2002; 39:450–454.
- 60. **Nihei K,** Shinomiya N, Kabayama H, *et al.* Wolff-Parkinson-White (WPW) Syndrome in Isolated Noncompaction of the Ventricular Myocardium (INVM) - Three Cases. Circ J. 2004; 68(1):82–84.
- 61. Ichida F, Hamamichi Y, Miyawaki T, *et al.* Clinical features of isolated noncompaction of the ventricular myocardium: Long-term clinical course, hemodynamic properties, and genetic background. Journal of the American College of Cardiology. 1999; 34:233–240.
- 62. **Razuin R,** Nurquin F, Shahidan MN, Julina MN. Sudden cardiac death with triple pathologies: A case report. Egypt Hear J. 2017; 69(2):157–160.
- 63. Joong A, Hayes DA, Anderson BR, *et al.* Comparison of Echocardiographic Diagnostic Criteria of Left Ventricular Noncompaction in a Pediatric Population. Pediatr Cardiol. 2017; 38(7):1493.
- 64. **Jenni R,** Oechslin E, Schneider J, *et al.* Echocardiographic and pathoanatomical characteristics of isolated left ventricular noncompaction: A step towards classification as a distinct cardiomyopathy. Heart. 2001; 86(6):666– 671.
- Stöllberger C, Gerecke B, Finsterer J, Engberding R. Refinement of echocardiographic criteria for left ventricular noncompaction. Int J Cardiol. 2013; 165(3):463–467.
- Ashwal AJ, Mugula SR, Samanth J, *et al.* Role of deformation imaging in left ventricular non-compaction and hypertrophic cardiomyopathy: an Indian perspective. Egypt Hear J. 2020; 72(1):1–8.
- 67. **Cortés M,** Oliva MR, Orejas M, *et al.* Usefulness of speckle myocardial imaging modalities for differential diagnosis of left ventricular non-compaction of the myocardium. Int J Cardiol. 2016; 223:813–818.
- Zuccarino F, Vollmer I, Sanchez G, *et al.* Left ventricular noncompaction: imaging findings and diagnostic criteria. AJR Am J Roentgenol. 2015;204 (5):W519-530.
- 69. **Petersen SE,** Selvanayagam JB, Wiesmann F, *et al.* Left ventricular non-compaction: Insights from

cardiovascular magnetic resonance imaging. J Am Coll Cardiol. 2005; 46(1):101–105.

- Thuny F, Jacquier A, Jop B, *et al.* Assessment of left ventricular non-compaction in adults: Side-byside comparison of cardiac magnetic resonance imaging with echocardiography. Arch Cardiovasc Dis. 2010; 103(3):150–159.
- 71. **Stamou SC,** Lefrak EA, Athari FC, *et al.* Heart transplantation in a patient with isolated non-compaction of the left ventricular myocardium. Ann Thorac Surg. 2004; 77(5):1806–1808.
- 72. **Oginosawa Y,** Nogami A, Soejima K, *et al.* Effect of cardiac resynchronization therapy in isolated ventricular noncompaction in adults: Follow-up of four cases. J Cardiovasc Electrophysiol. 2008; 19(9):935–938.
- 73. Shimamoto T, Marui A, Yamanaka K, *et al.* Left ventricular restoration surgery for isolated left ventricular noncompaction: Report of the first successful case. Journal of Thoracic and Cardiovascular Surgery. 2007; 134:246–247.

- 74. **Basson AL,** Essop MR, Libhaber E, Peters F. Family screening in black patients with isolated left ventricular non-compaction: The Chris Hani Baragwanath experience. Cardiovasc J Afr. 2020; 31(4):180–184.
- 75. **Casas G,** Oristrell G, Rodriguez-Palomares J, *et al.* P2250 Role of family screening and genetic testing in left ventricular noncompaction. Eur Heart J. 2018; 39:39.
- 76. **Finsterer J,** Stollberger C, Fazio G. Neuromuscular disorders in left ventricular hypertrabeculation/noncompaction. Curr Pharm Des. 2010; 16(26):2895–904.
- Ozgur S, Senocak F, Orun UA, *et al.* Ventricular non-compaction in children: clinical characteristics and course. Interact Cardiovasc Thorac SurgMar; 2011; 12(3):370–373.
- Aung N, Doimo S, Ricci F, *et al.* Prognostic significance of left ventricular noncompaction: Systematic review and meta-analysis of observational studies. Circ Cardiovasc Imaging. 2020; 13:1.